



Case Report

Scoliosis: Deformity correction surgery a ultra-short case report

Sridhar K^{1*}, Satish K², Selvin Prabhakar V³

¹Director, Neurosciences, Radial Road, Chennai, Tamil Nadu

²Senior Consultant- Neurosurgery, Radial Road, Chennai, Tamil Nadu

³Consultant – Spine Surgery, Radial Road, Chennai, Tamil Nadu

*Correspondence

Abstract

Background: Surgical intervention for adolescent idiopathic scoliosis (AIS) is indicated for progressive curves exceeding 45–50°. In this case postoperative outcomes demonstrated significant improvement in both thoracic kyphosis and patient-reported self-image, with mobilization.

Key words: Neuroaxial anomalies; Scoliosis

1. Case Presentation

14 years old female, came with the complaints of progressive rib hump since last 2 years

MRI – No Congenital / Neuroaxial anomalies

Neurological Examination- Normal

2. Radiology/ Investigations



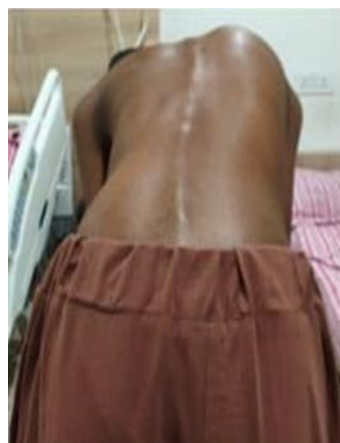

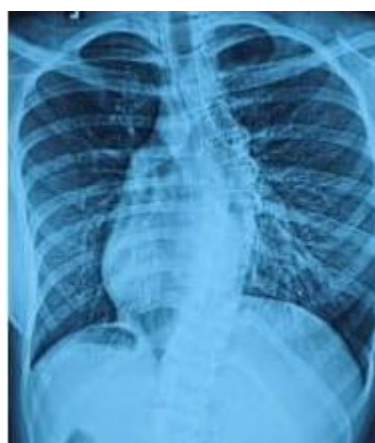

Citation: Sridhar K, Satish K, Selvin Prabhakar V. Scoliosis-Deformity Correction Surgery. *Kauverian Med J.* 2026;3(3):110-111.

Academic Editor: Dr. Venkita S. Suresh

ISSN: 2584-1572 (Online)



Copyright: © 2026 by the authors. Submitted for possible open access publication under the terms and conditions.

3. Management

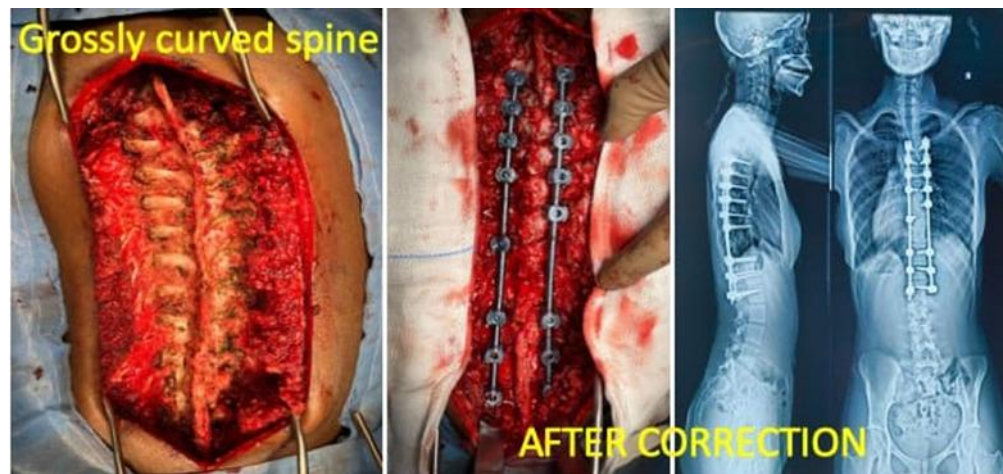

Fig (1): Kibs spine deformity clinic for specialised approach to complex spine deformities