



Diagnostic Images

Diagnostic Images: CT brain spotters

Meenakshi Paramasivan *

Department of Radiology, Kauvery Hospital, Tirunelveli, Tamil Nadu

*Correspondence

Clinical Images



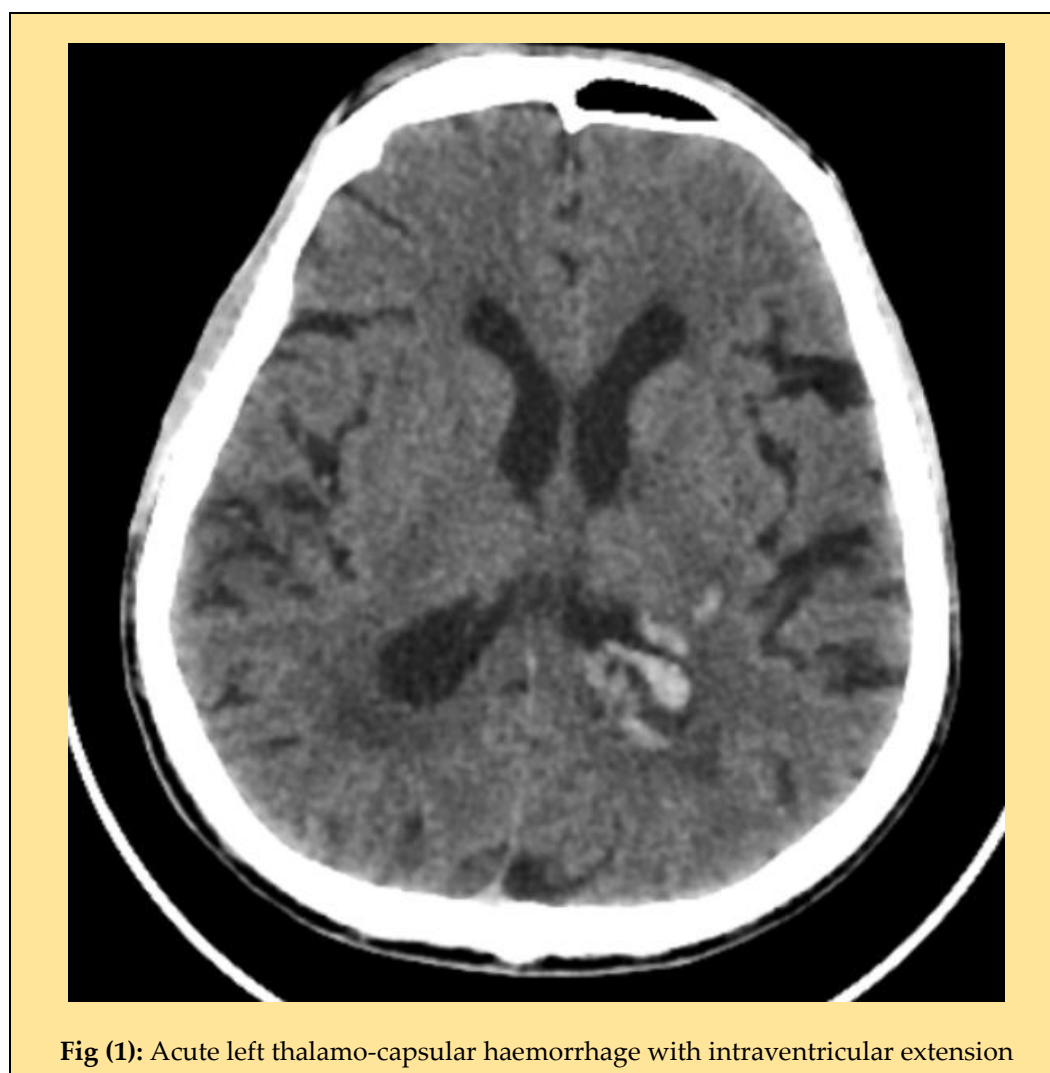

Citation: Meenakshi Paramasivan. Diagnostic Images: CT brain spotters. *Kauverian Med J.* 2026;3(3):53-58.

Academic Editor: Dr. Venkita S. Suresh

ISSN: 2584-1572 (Online)



Copyright: © 2026 by the authors. Submitted for possible open access publication under the terms and conditions.

Fig (1): Acute left thalamo-capsular haemorrhage with intraventricular extension



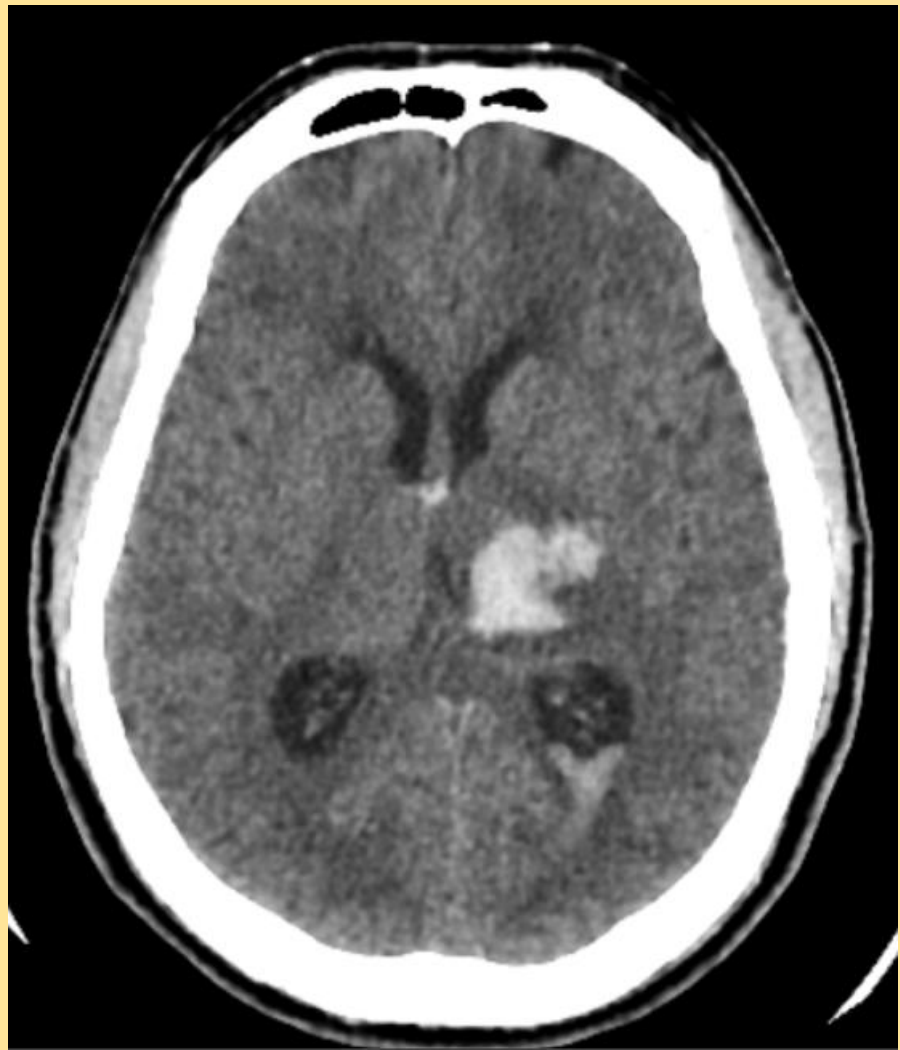

Fig (2): Acute left thalamo-ganglio-capsular haemorrhage with intraventricular extension



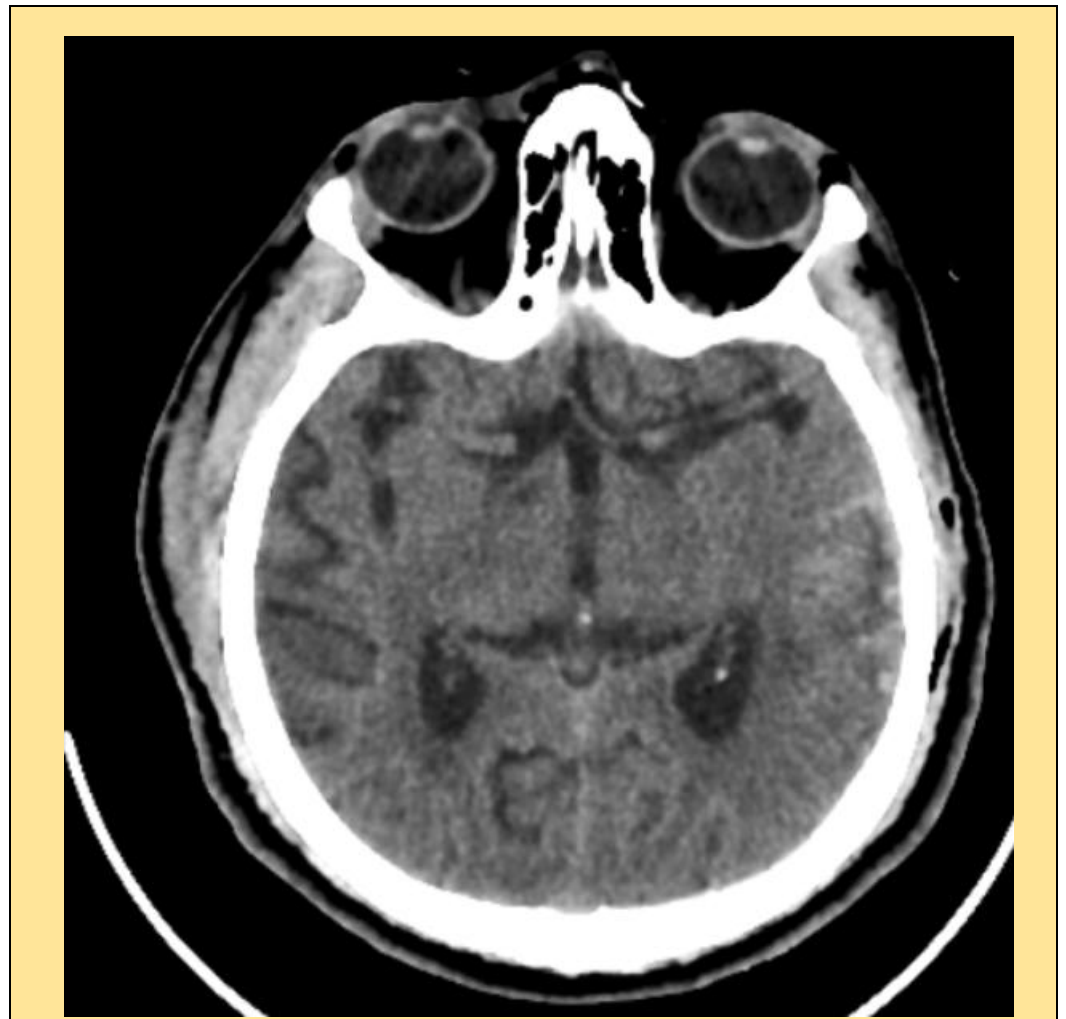

Fig (3): Contrecoup injury of brain - Subgaleal haematoma in right temporo-parietal region with fracture right temporal bone - Haemorrhagic contusion SAH SDH left temporo-parietal region



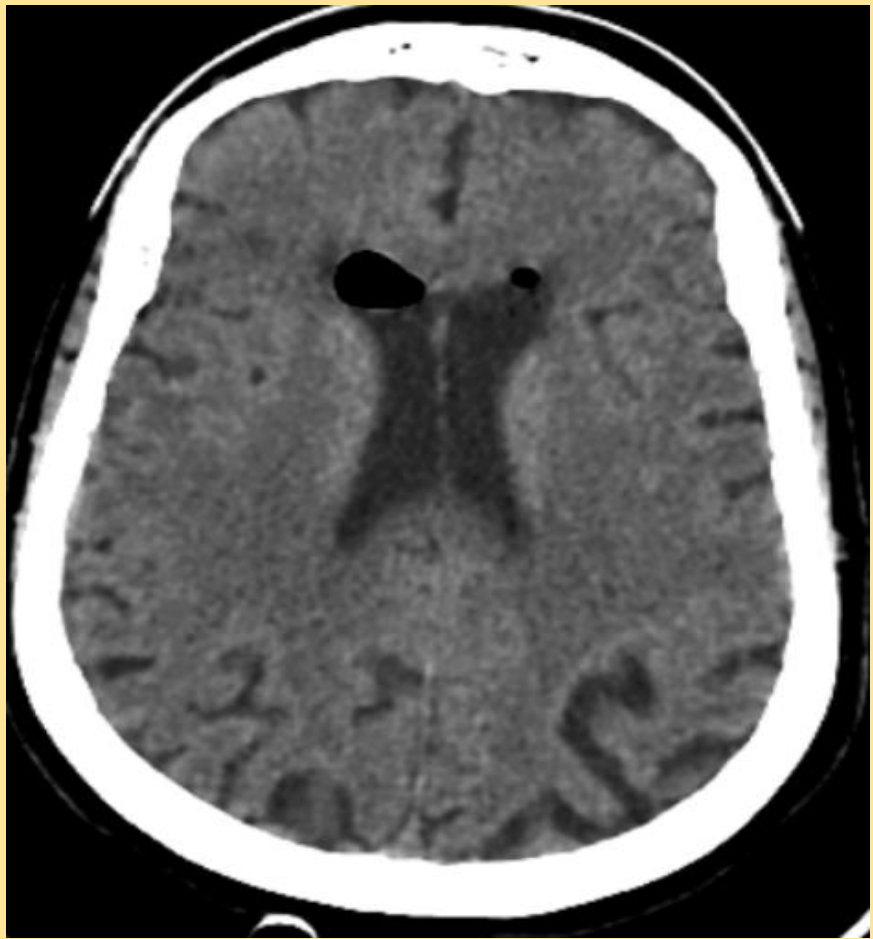

Fig (4): Pneumoventricle-Sequelae to epidural anaesthesia



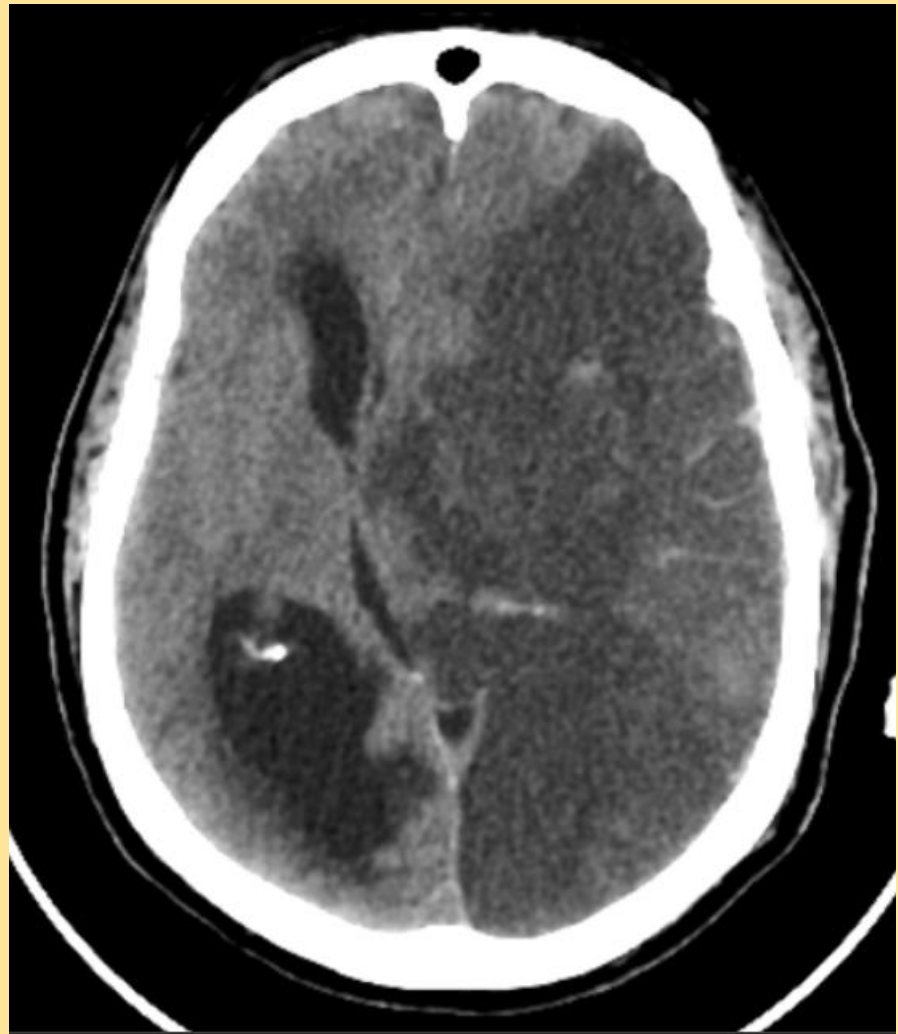

Fig (5): Acute left hemispheric infarct with haemorrhage edema mass effect midline shift and herniation



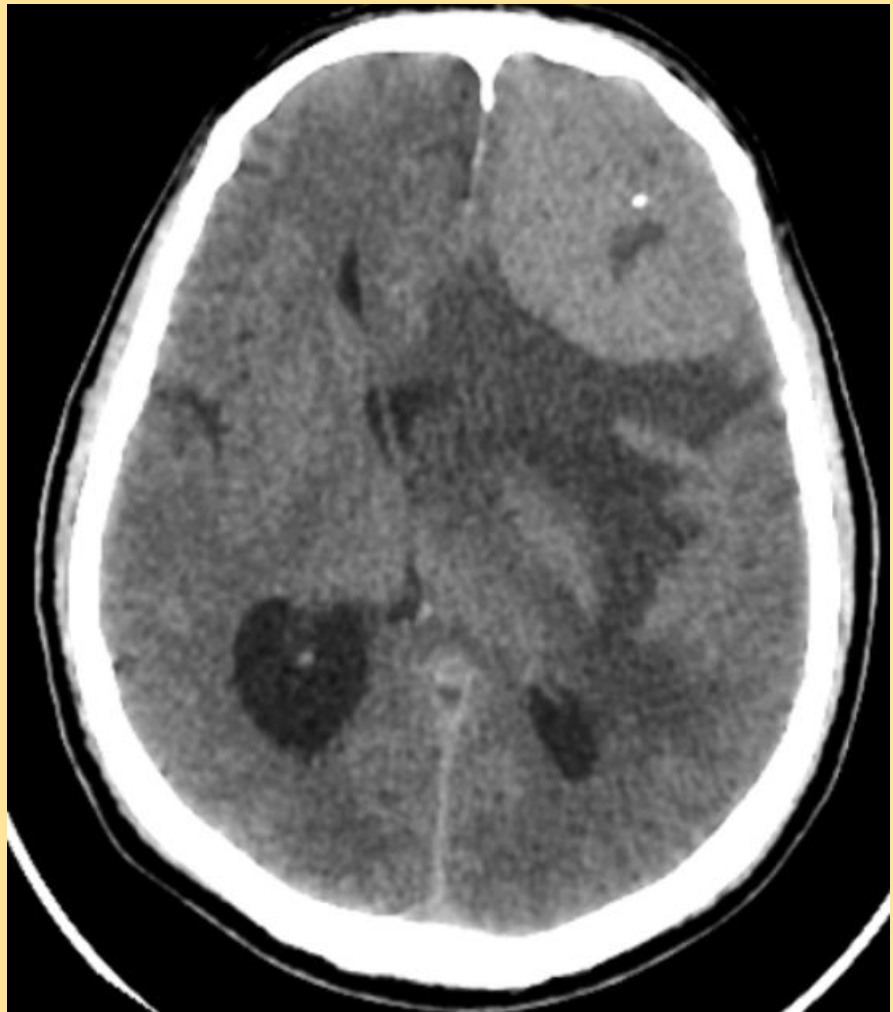

Fig (6): Left frontal meningioma